

Cardiovascular magnetic resonance imaging and computed tomography in patients with suspected coronary artery disease



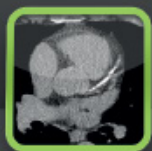

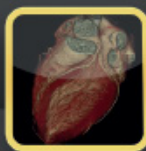

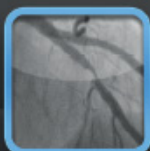

Jan Groothuis